Skull, Frontal View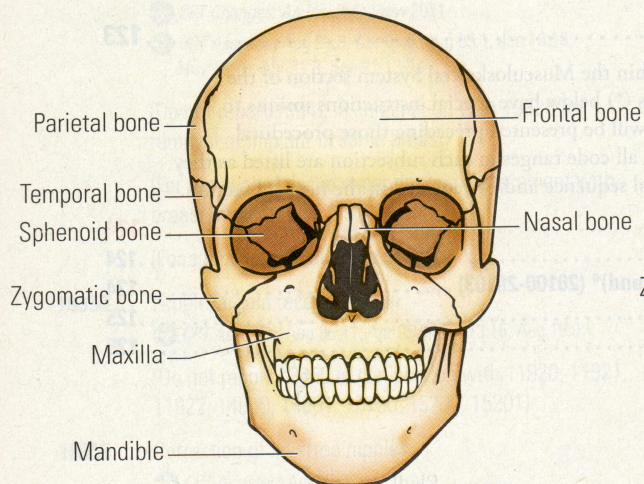 **Skull, Lateral View**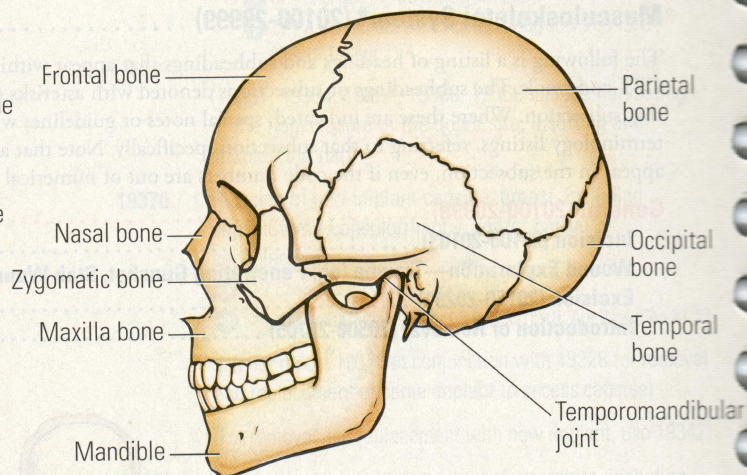 **Thoracic Vertebra—Superior View**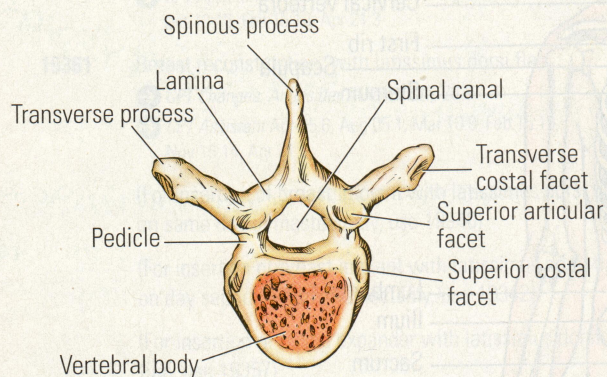 **Lumbar Vertebra—Superior View**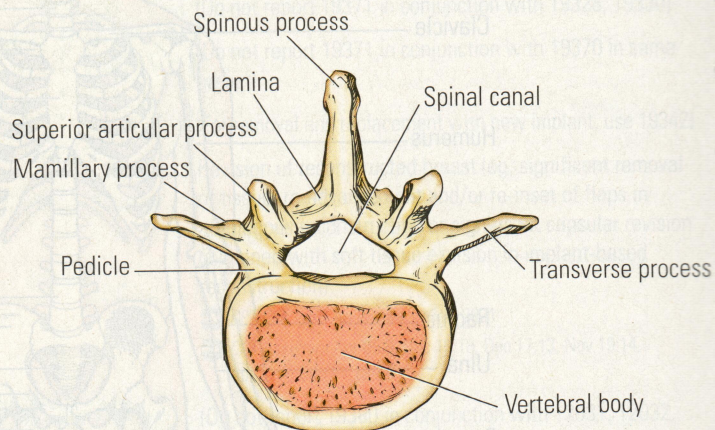 **Lumbar Vertebrae—Lateral View**